

121: 70+C

DFOV 35.3cm
SOFT

21 Dec 200
51
PT:1.



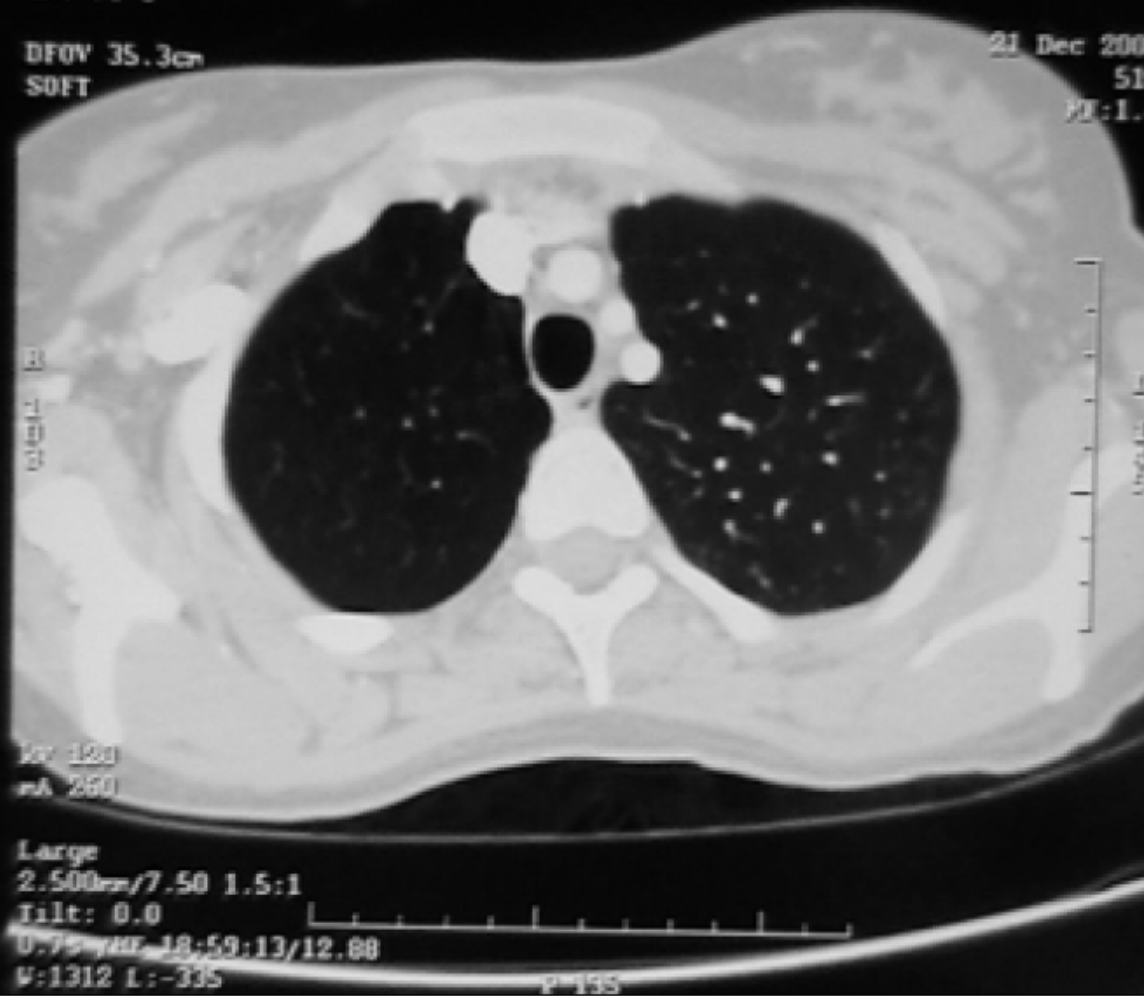

Figure 3. Decrease in the bronchovascular view in the right hemithorax.