

DR ZEKAI TAHIR BURAK
Map5

20/10/04 17:00:55

GE HTZ
08

GE

3.5MHz
FA: M
EE: L
CN64
12cm
DR66
CS4



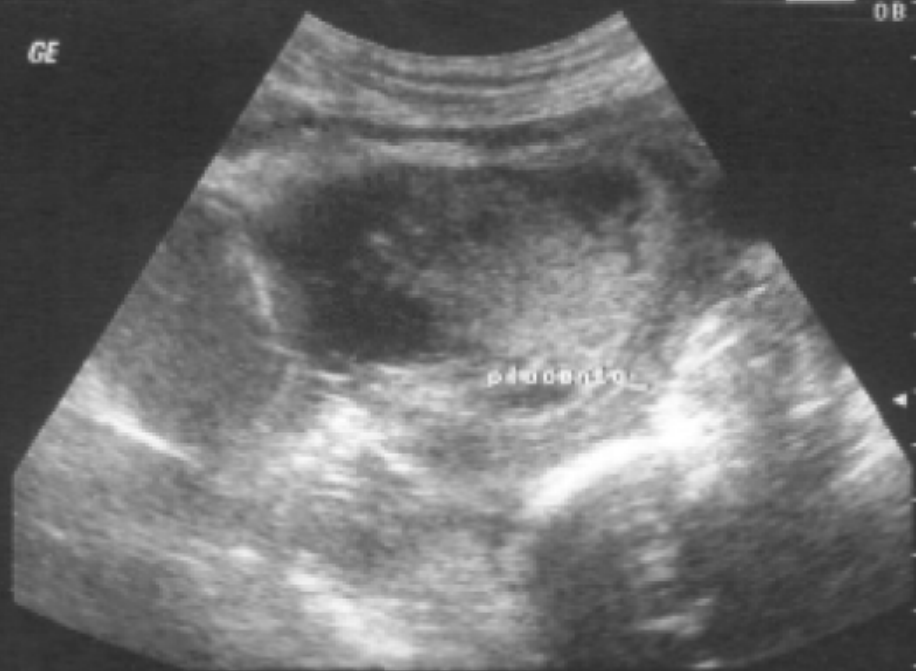

Figure 2. Ruptured rudimentary uterine horn with echolucent myometrium layer around echogenic placenta just near to fetal head in abdomen